# **Case reports**

# *Capillaria hepatica* infection: a rare differential for peripheral eosinophilia and an imaging dilemma for abdominal lymphadenopathy

# Rajaram Sharma, Amit K. Dey, Kartik Mittal, Puneeth Kumar, Priya Hira

Department of Radiology, Seth GS Medical College and KEM Hospital, Acharya Donde Marg, Mumbai – 400012, India

Corresponding author: Amit K. Dey; e-mail: amit5kem@gmail.com

**ABSTRACT.** *Capillaria hepatica* which accidentally infects humans is a zoonotic parasite of mammalian liver, primarily rodents and causes hepatic capillariasis. The diagnosis is difficult because of the non-specific nature of clinical symptoms, leading to misdiagnosis and can be confirmed only through liver biopsy or on autopsy results. This paper is written with an objective to report a new case of hepatic capillariasis as a rare differential for peripheral eosinophilia and an imaging dilemma for abdominal lymphadenopathy.

Key words: Capillaria hepatica, liver biopsy, treatment, CT scan, child, India

## Introduction

*Capillaria hepatica* which accidentally infects humans [1] is a zoonotic parasite of mammalian liver, primarily rodents [2]. It is a nematode of the family Trichocephalidea, class Tricuroidea and was discovered by Bancroft in 1893 [3]. The diagnosis is difficult and can be confirmed only through liver biopsy or on autopsy. There is formation of granulomatous inflammation along with necrosis [1]. Majority of cases reported were in children, may be due to frequent soil-hand mouth contact [4]. This paper is written with an objective to report a new case of hepatic capillariasis in a pediatric patient in India confirmed by liver biopsy.

#### **Case presentation**

A 3-year-old boy came with the chief complaints of fever (moderate to high grade) since two months and upper abdominal distension since three weeks. History of pica was present. No history of cough, lymphadenopathy or Koch's contact was present. Child was vegetarian and belonged to lower socioeconomic strata. Pallor and mild hepatomegaly was seen on physical examination. On routine blood investigations 68 percent eosinophilia was reported. WBC count was 44300, polymorphs 23%, lymphocytes 8%. Chest x-ray was normal. Patient was treated with albendazole for three days but eosinophilia was persistent even after that. Patient was further investigated with IGE levels and LFT which were normal. Subsequently, ultrasonography was done which showed mild hepatomegaly, however no focal lesion was seen. So bone marrow biopsy was done in view of persistent eosinophilia which revealed reactive pattern of eosinophilia with no underlying bone marrow pathology. A CT scan of abdomen was done which showed diffuse subcentimetric hypodense lesions in liver and nonnecrotic retro and para aortic and portal lymphadenopathy measuring 3-4cm raising suspicion of lymphoma (Fig. 1a-d). Finally liver biopsy was done due to inconclusive diagnosis which necrotizing granulomatous showed inflammation of liver parenchyma secondary to parasitic infection, special stains highlighting the pathognomic eggs of Capillaria hepatica (Fig. 2). The child was treated simultaneously with albendazole and steroid for two weeks and Diethylcarbamazine for 21 days. On follow up the

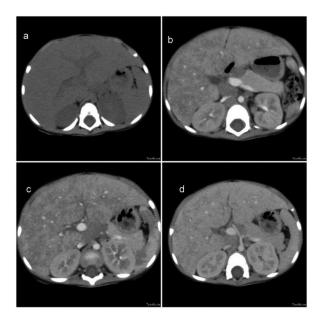

Fig. 1a. Axial plain CT image at the level of porta show increased soft tissue around aorta, porta hepatis with mild hepatomegaly

Fig. 1b–d. Axial contrast enhanced CT images (arterial and venous phase) show ill defined, sub-centimetric hypodense nodules throughout the liver; however margins of the liver are smooth. Homogenously enhancing lymph nodes of size ranging from 2–4 cm are seen in para and preaortic region with smooth extrinsic compression on portal vein, hepatic artery and coeliac trunk. Spleen and kidneys are normal.

child recovered and eosinophilia levels were normal.

## Discussion

Capillaria hepatica has monoxenic life cycle

[1]. Both, the adult and larva form remain in the liver of the host organism [5]. *Capillaria hepatica* is usually found in the liver of rats, mice, dogs, cats, pigs, monkeys and rabbit, whereas humans are infected accidentally [1].

The eggs are 54–65 $\mu$ m in length and 29–33  $\mu$ m in width, bioperculated, elliptical in shape, double enveloped external envelope is thinner than internal having sagittal striae between them. The eggs reach the soil either by decay of the infected host carcass, or through the feces of a predator that has fed upon the infected host [1]. The infection is acquired either by ingesting the food or soil contaminated [1,6] with embryonic egg or non-embryonic eggs called as genuine and spurious infection, respectively [1]. While the later results in gastrointestinal symptoms [5] the former may pass through the intestinal wall and via portal vein and may lodge in liver or other organs where they grow into adult form [7]. The mature form mates producing millions of egg in liver and the organism dies in around 40-60 days [1].

The larva that hatches from embryonated eggs moves to the intestine and subsequently to the liver where they mature and mate. It also moves to other organs like the lungs and the spleen where it doesn't mature and dies almost immediately. Symptoms of hepatic capillariasis range from mild to severe with varied symptoms. Apart from the classic triad of persistent fever, hepatomegaly, eosinophilia others are respiratory alterations, vomiting, splenomegaly, pneumonitis, extreme weakness, constipation, abdominal distension, and sometimes ascites and malnutrition [1]. In earlier stages immature worms

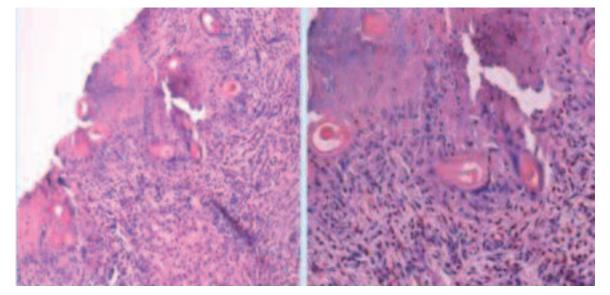

Fig. 2. Necrotic worms surrounded by a capsule of macrophages mixed with lymphocytes (H and E 100×)

without eggs are seen in infected host followed by, adult worms and eggs along with granulomatous inflammation in advanced cases. In the end stages eggs are seen with inflammation and fibrosis of liver parenchyma without adult worms [8].

Capillaria hepatica may be associated with lymphadenopathy which can be detected on CT scan [8]. Because it has no specific clinical symptoms and is very rare therefore it's a diagnostic dilemma and frequent misdiagnosis have been made [12]. A definitive diagnosis in the case of hepatic capillariasis can be made only by obtaining a liver biopsy but then biopsy is a traumatic diagnostic approach [13]. Since no immunodiagnostic method is currently available and the detection of eggs in the feces only characterizes a spurious infection it is a diagnostic difficulty [1]. One of the diagnostic difficulties is false positive serologic test with other conditions like toxocariasis [1]. The infection of larva migrans, diffuse infection by Strongyloides stercoralis, ascaridiasis of the liver, amebic hepatitis, infectious hepatitis, pyogenic hepatitis produces similar clinical condition and hence need to be differentiated clinically [1,9]. Anti-nematoid drugs like thiabendazole or albendazole for 3 months is the treatment of choice. Ivermectin can also be used as an alternative. Since, eggs remain in the liver as drugs are ineffective against the eggs, lesions will not heal [1]. To reduce the granulomatous inflammation steroids can be used [10,11]. Clinical manifestation of varying intensity can develop. Severity of infection decides prognosis and can range from mild to severe and even fatal. Hepatomegaly may be present even after treatment which gradually subsides over a period of months to year [1].

Considering the high prevalence of *C. hepatica* infection of rats in large cities and in areas with unhygienic and poor socioeconomic conditions rodent control in zoos and houses and improving the socioeconomic conditions are important methods of prevention. Also because it is more common in less than 5 years of age population due to frequent soil hand mouth contact preventing such practices can help in prevention of the disease. Animal Disease Surveillance Plan also needs to be carried out to prevent outbreaks [1,12,14].

#### Conclusions

In India abdominal lymphadenopathy is mostly due to tuberculosis and lymphoma. However,

parasitic infection like *Capillaria hepatica* should also be kept in mind. A complete clinical, biochemical and radiological co-relation may help to clinch this rare diagnosis of parasitic infection and rule out other differentials of abdominal lymphadenopathy. Although it is a diagnostic dilemma though traumatic still liver biopsy remains the gold standard for diagnosis of this rare entity. Preventive measures need to be taken for stopping outbreaks.

#### References

- [1] Sawamura R., Fernandes M.I., Peres L.C., Galvăo L.C., Goldani H.A., Jorge S.M., de Melo Rocha G., de Souza N.M. 1999. Hepatic capillariasis in children: report of 3 cases in Brazil. *The American Journal of Tropical Medicine and Hygiene* 61: 642-647.
- [2] Bancroft T.L. 1893. On the whip-worm of the rats liver. Journal and Proceedings of the Royal Society of New South Wales 27: 86-90.
- [3] Moravec F. 1982. Proposal of a new systematic arrangement of nematodes of the Family Capillariidae. *Folia Parasitologica* 29: 119-132.
- [4] Wang Z.Q., Cui J., Wang Y. 2011. Persistent febrile hepatomegaly with eosinophilia due to hepatic capillariasis in Central China. *Annals of Tropical Medicine and Parasitology* 105: 469-472.
- [5] Berger T., Degrémont A., Gebbers J.O., Tönz O. 1990. Hepatic capillariasis in a 1-year-old child. *European Journal of Pediatrics* 149: 333-336.
- [6] Rey L. 1991. (Ed.). *Trichuris, Trichinella* e outros nematóides. In: *Parasitologia*. 2nd edition. Rio de Janeiro, Guanabara Koogan Brazil: 565-571.
- [7] Terrier P., Hack I., Hatz C., Theintz G., Roulet M., 1999. Hepatic capillariasis in a 2-year-old boy. *Journal of Pediatric Gastroenterology and Nutrition* 28: 338-340.
- [8] Klenzak J., Mattia A., Valenti A., Goldberg J. 2005. Hepatic capillariasis in Maine presenting as a hepatic mass. *The American Journal of Tropical Medicine* and Hygiene 72: 651-653.
- [9] Huntley C.C. 1986. Visceral larva migrans. In: Infections Diseases and Medical Microbiology. (Eds. A.I. Braude, C.E. Davis, J. Fierer). 2nd edition. Philadelphia, W.B. Saunders Company: 1540-1543.
- [10] Nabi F., Palaha H.K., Sekhsaria D., Chiatale A. 2007. *Capillaria hepatica* infestation. *Indian Pediatrics* 44: 781-782.
- [11] Pereira V.G., Franca L.C.M. 1983. Successful treatment of *Capillaria hepatica* infection in an acutely ill adult. *The American Journal of Tropical Medicine and Hygiene* 32: 1272-1274.
- [12] Galvăo V.A. 1981. Capillaria hepatica: an evaluation of its pathogenic role in man. Memórias do Instituto Oswaldo Cruz 76: 415-433.

- [13] Li C.D., Yang H.L., Wang Y. 2010. Capillaria hepatica in China. World Journal of Gastroenterology 16: 698-702.
- [14] Assis B.C.A., Cunha L.M., Baptista A.P., AndradeZ.A. 2004. A contribution to the diagnosis of *Capillaria hepatica* infection by indirect

immunofluorescence test. *Memórias do Instituto Oswaldo Cruz* 99: 173-177.

Received 17January 2015 Accepted 23 February 2015